INTÉRÊTS DU 3D

Institut Arnaud Tzanck

3D : Intérêts pour localiser un prolapsus de la valve mitrale

Cas 1: Prolapsus mitral

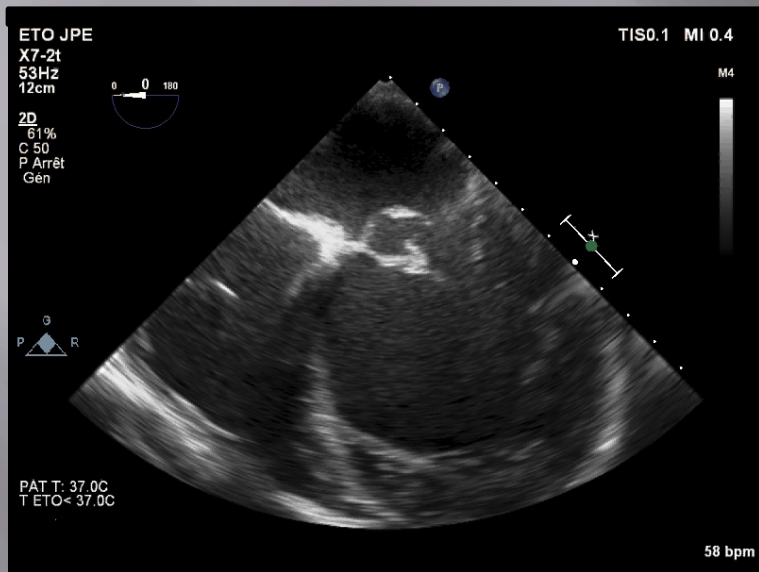

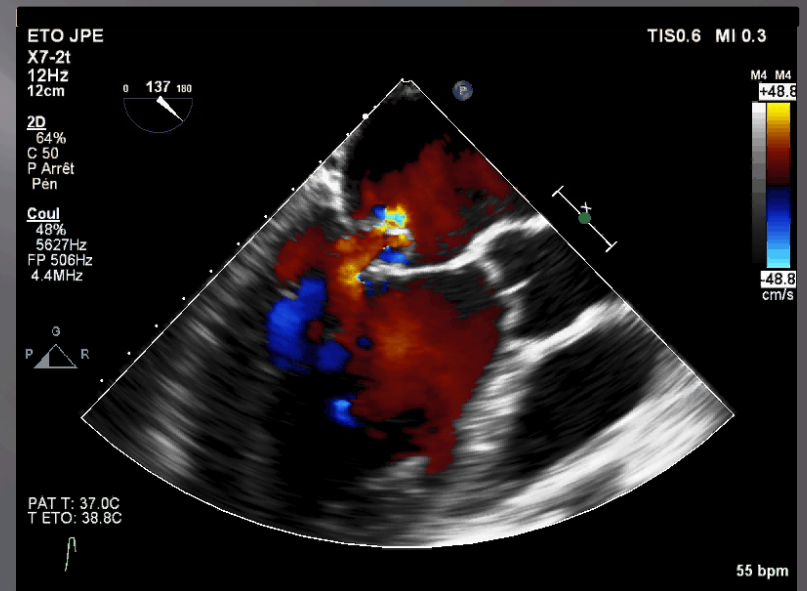

Cas 1: Prolapsus mitral

□ Rupture ?



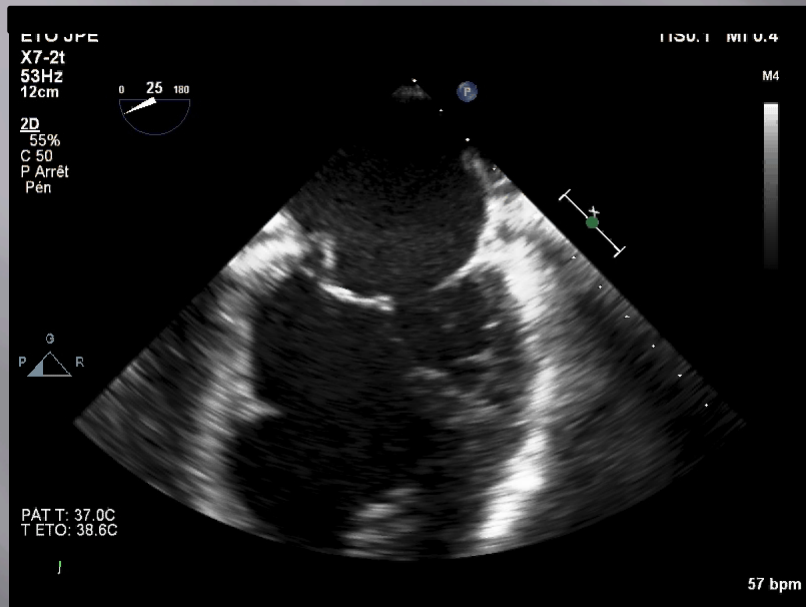

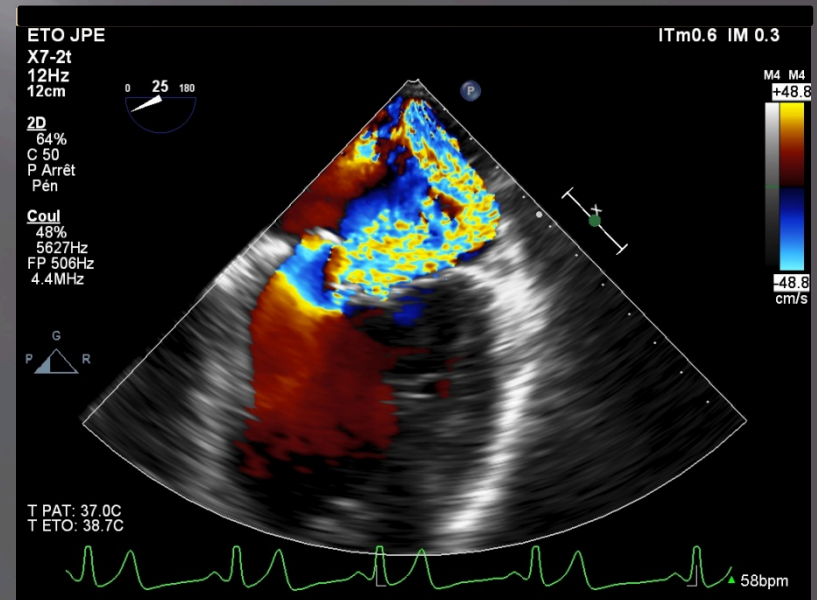

Cas 1: Prolapsus mitral



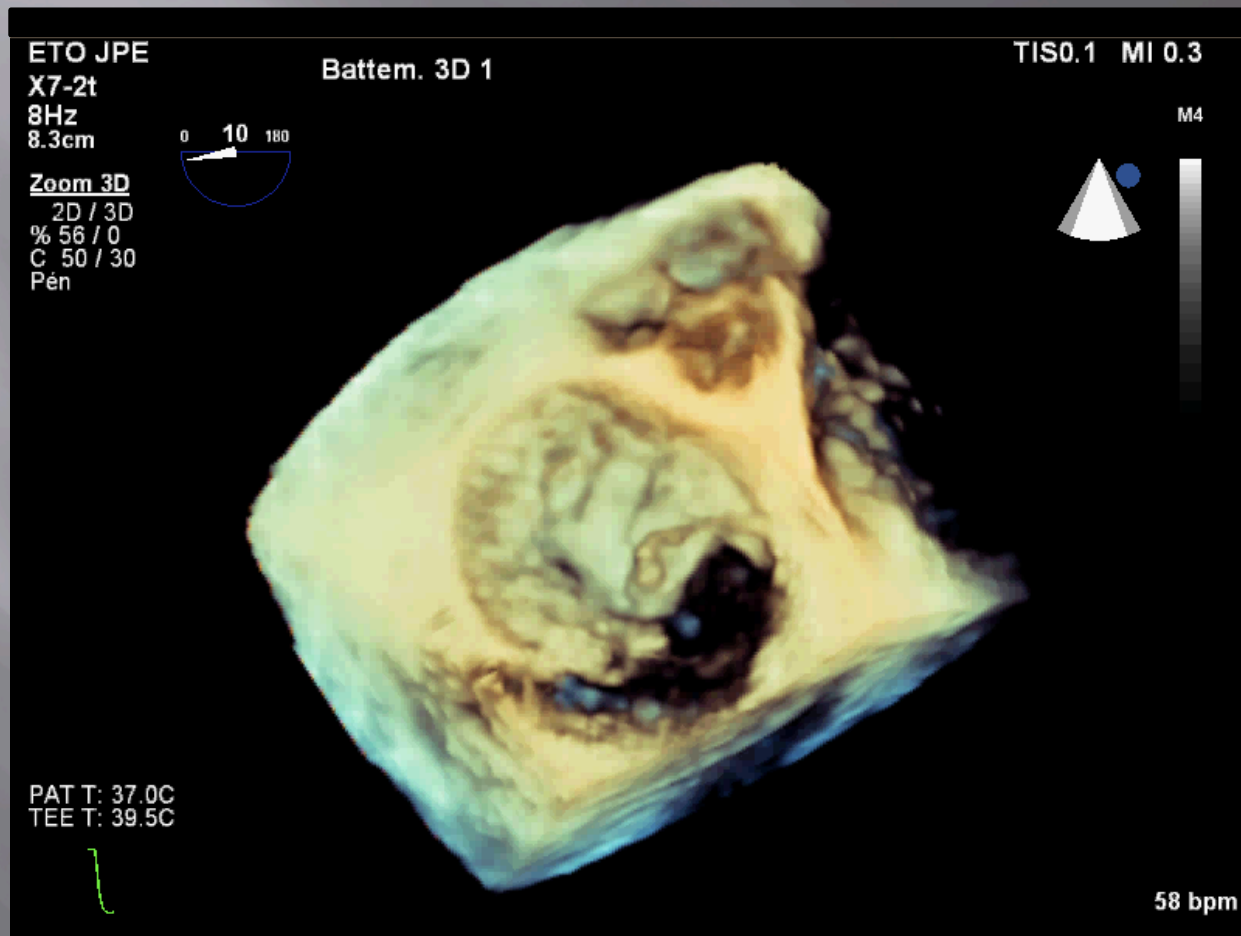

Cas 1: Prolapsus mitral

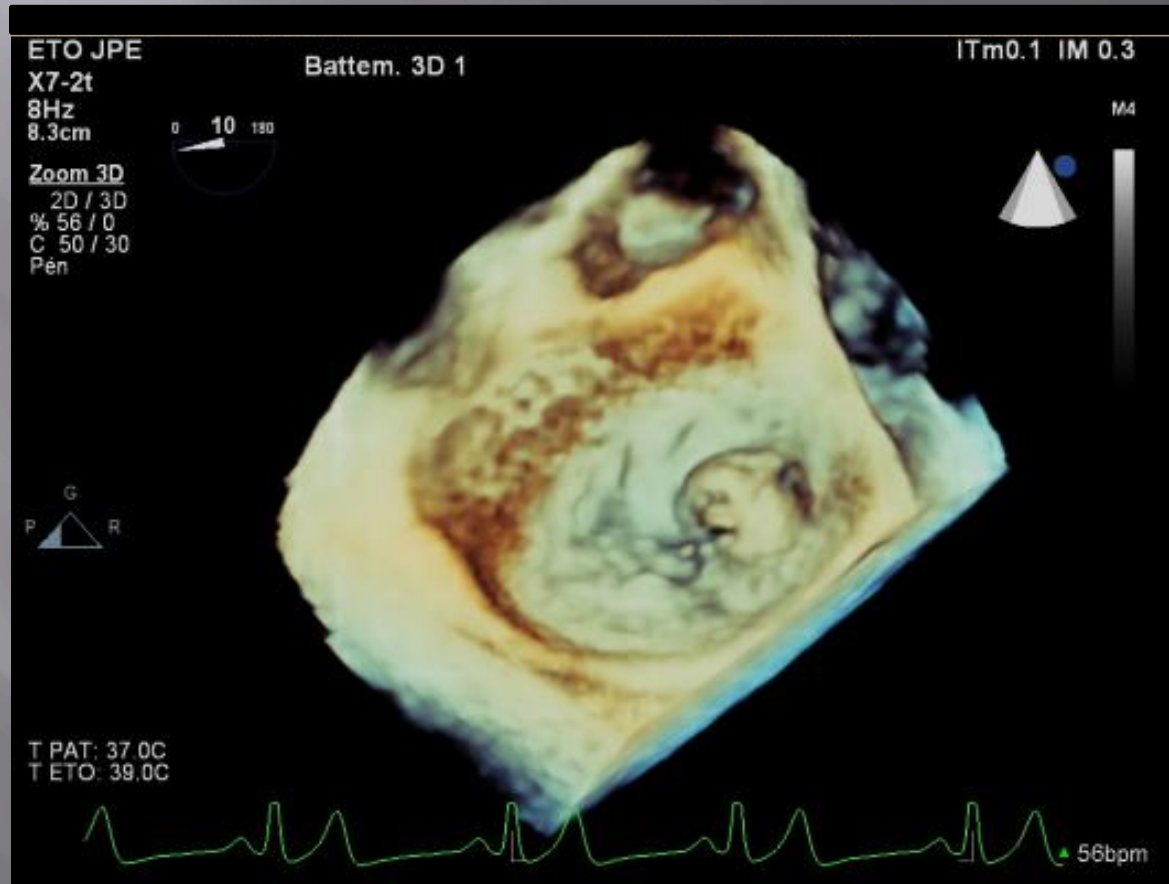

Cas 1: Prolapsus mitral

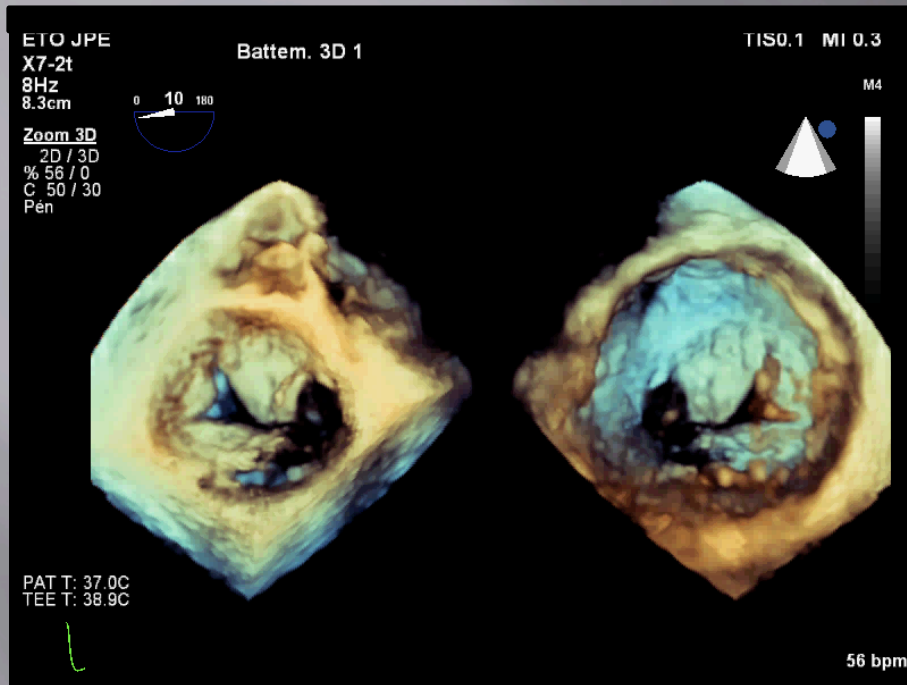

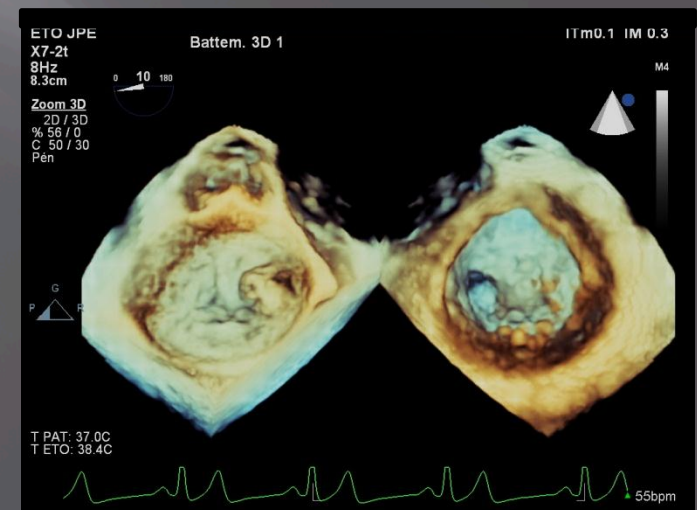

**3D : Intérêts pour localiser un prolapsus
de la valve mitrale avec rupture de
cordage**

Cas 2

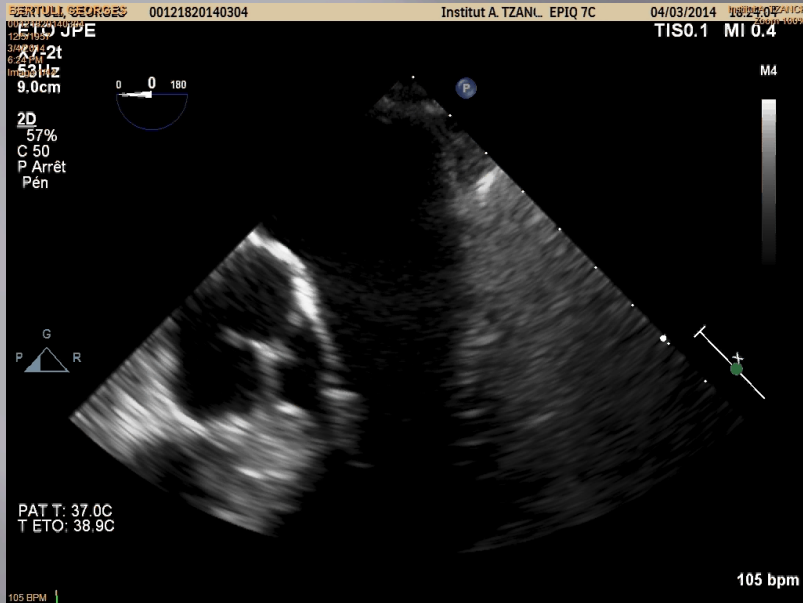

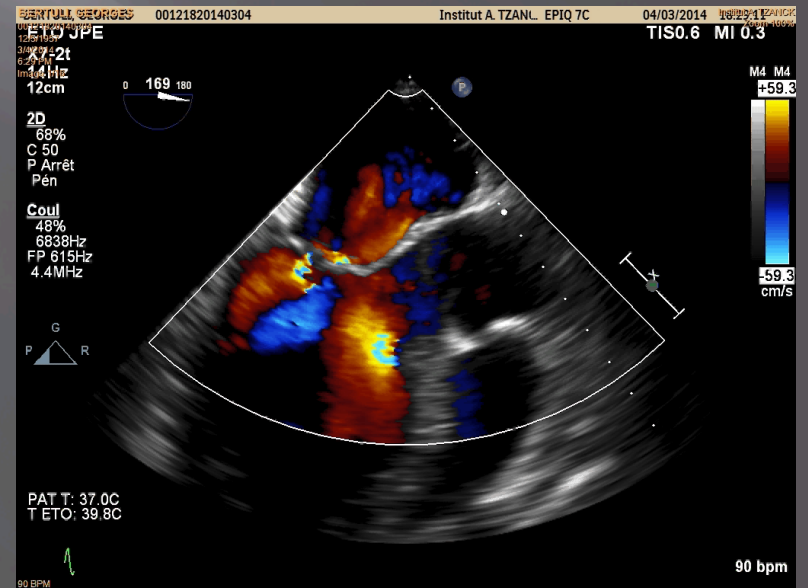

Cas 2

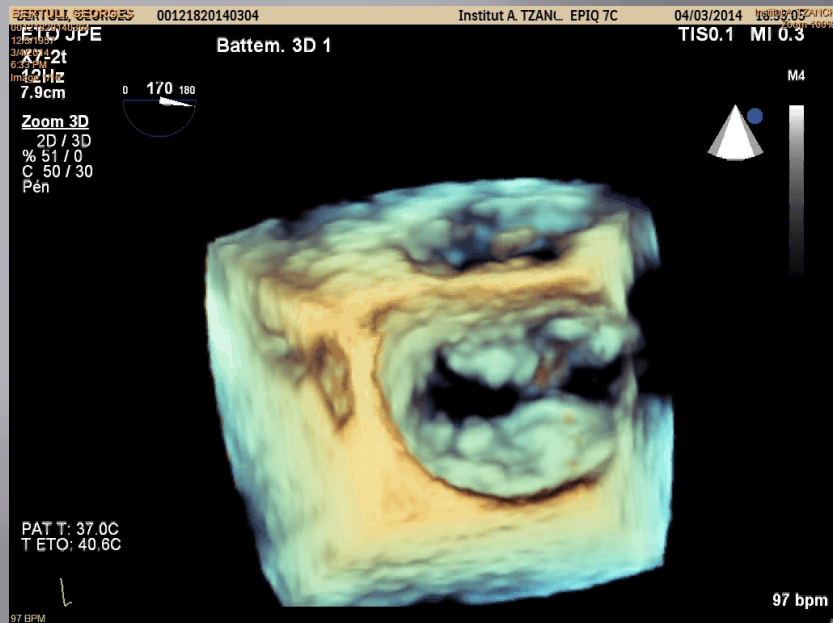

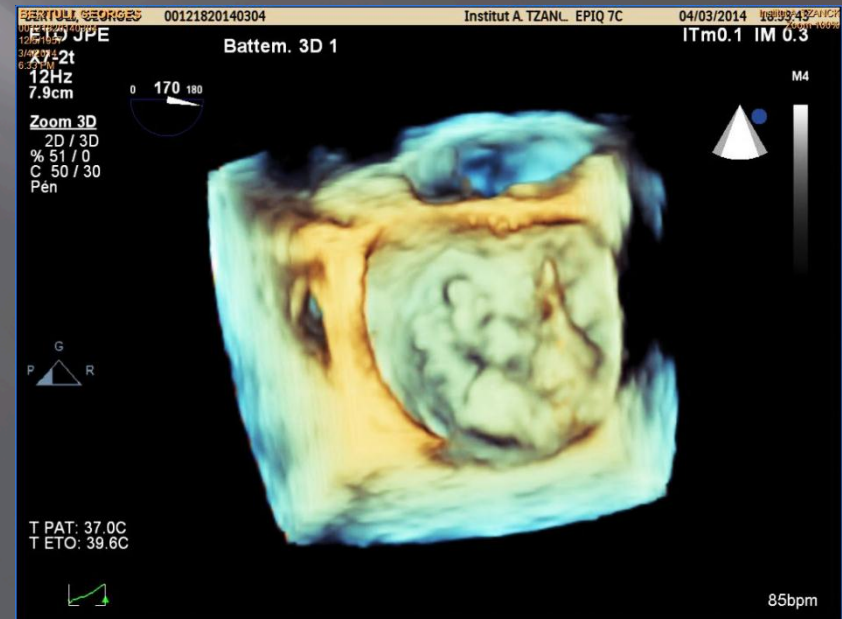

3D: Hémoptysie

Cas 3 : Hémoptysie

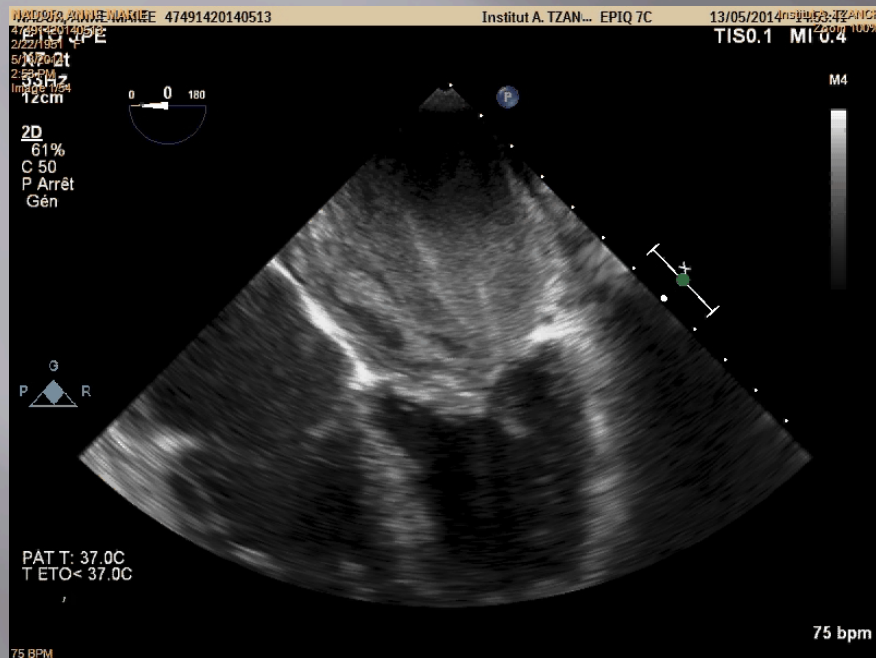

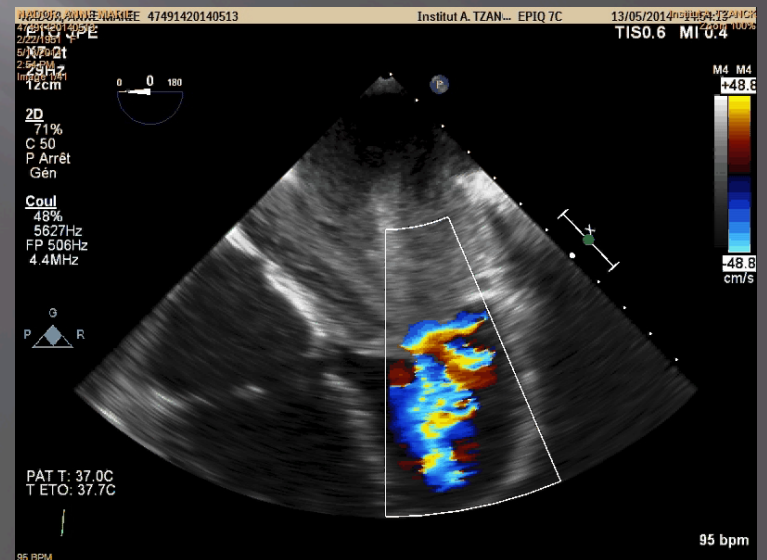

Cas 3 : Hémoptysie



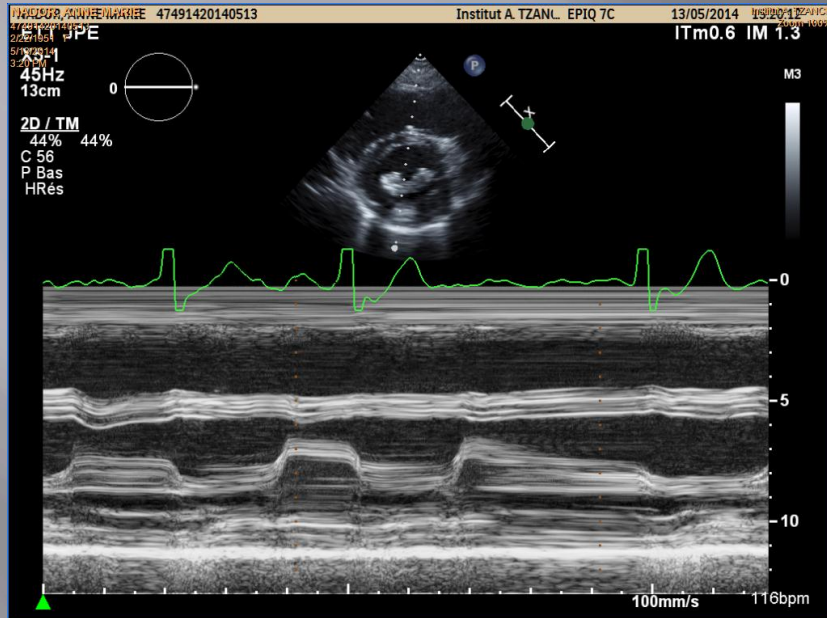

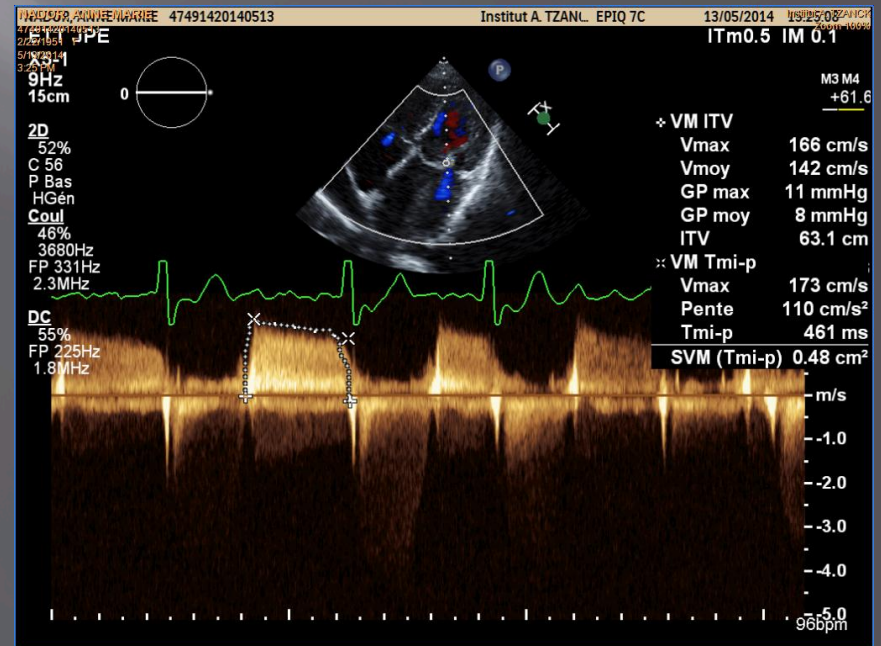

Cas 3 : Hémoptisie

▣ Mesures RM et 3D ?



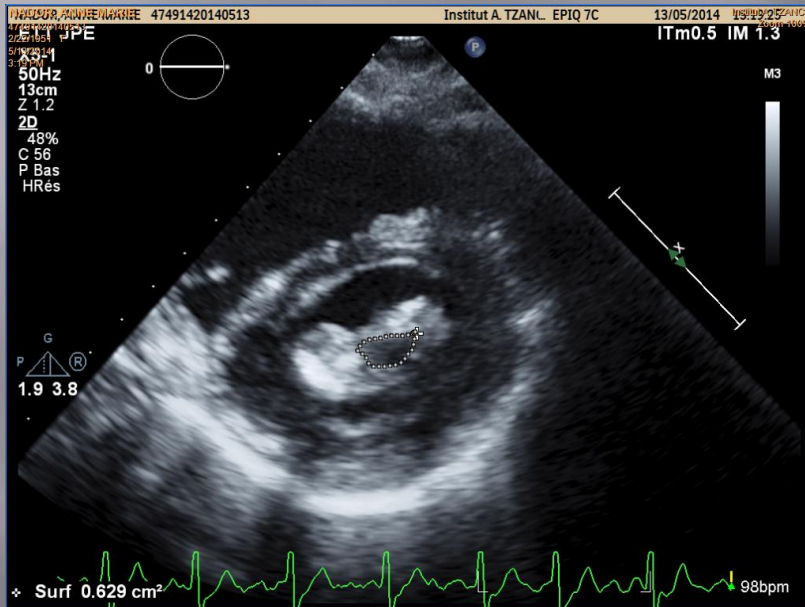

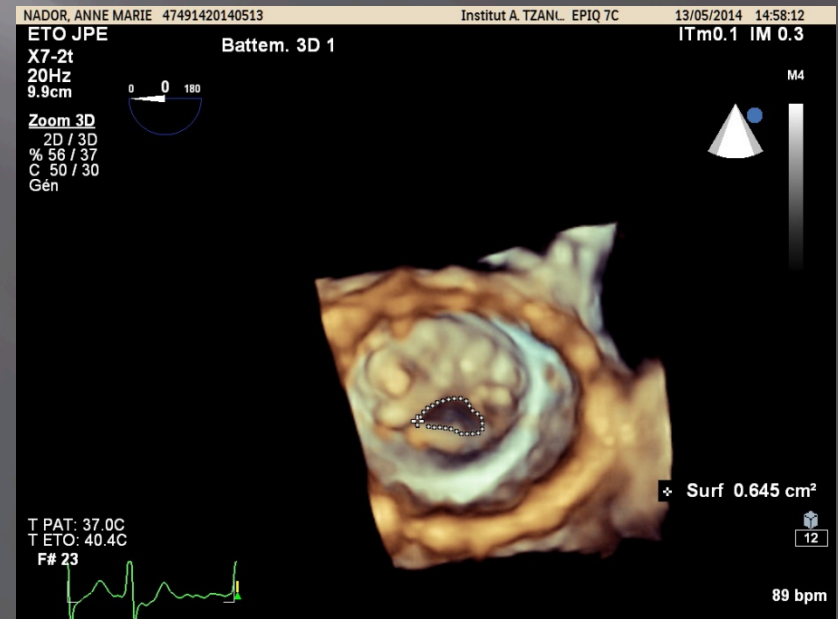

Cas 3 : Hémoptisie

