



UNE CAUSE RARE D'INFARCTUS DU MYOCARDE CHEZ LES SUJETS JEUNES

Dr JEAN PIERRE ELBEZE IAT

CARDIO JPE

X5-1
50Hz
16cm
Z 2.0
2D
61%
C 50
P Bas
HRés



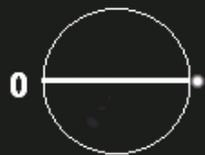

TIS0.4 MI 1.3

P

M3

0

G
P   R
1.6 3.2

+ Dist 0.948 cm
× Dist 0.440 cm

109bpm

CARDIO JPE

X5-1
50Hz
16cm

TIS0.4 MI 1.3

M3



P

2D
61%
C 50
P Bas
HRés



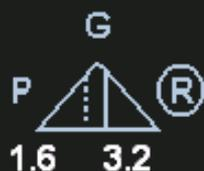

110 bpm

CARDIO JPE

X5-1

50Hz

17cm

Z 1.7

2D

61%

C 50

P Bas

HRés

TIS0.4

MI 1.3



M3



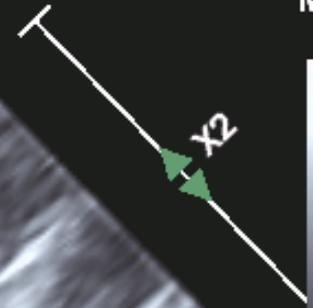

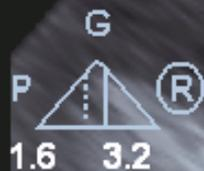

110 bpm

CARDIO JPE

X5-1
50Hz
15cm



TIS0.4 MI 1.3

M3

2D
62%
C 50
P Bas
HRés



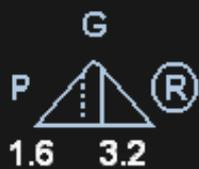

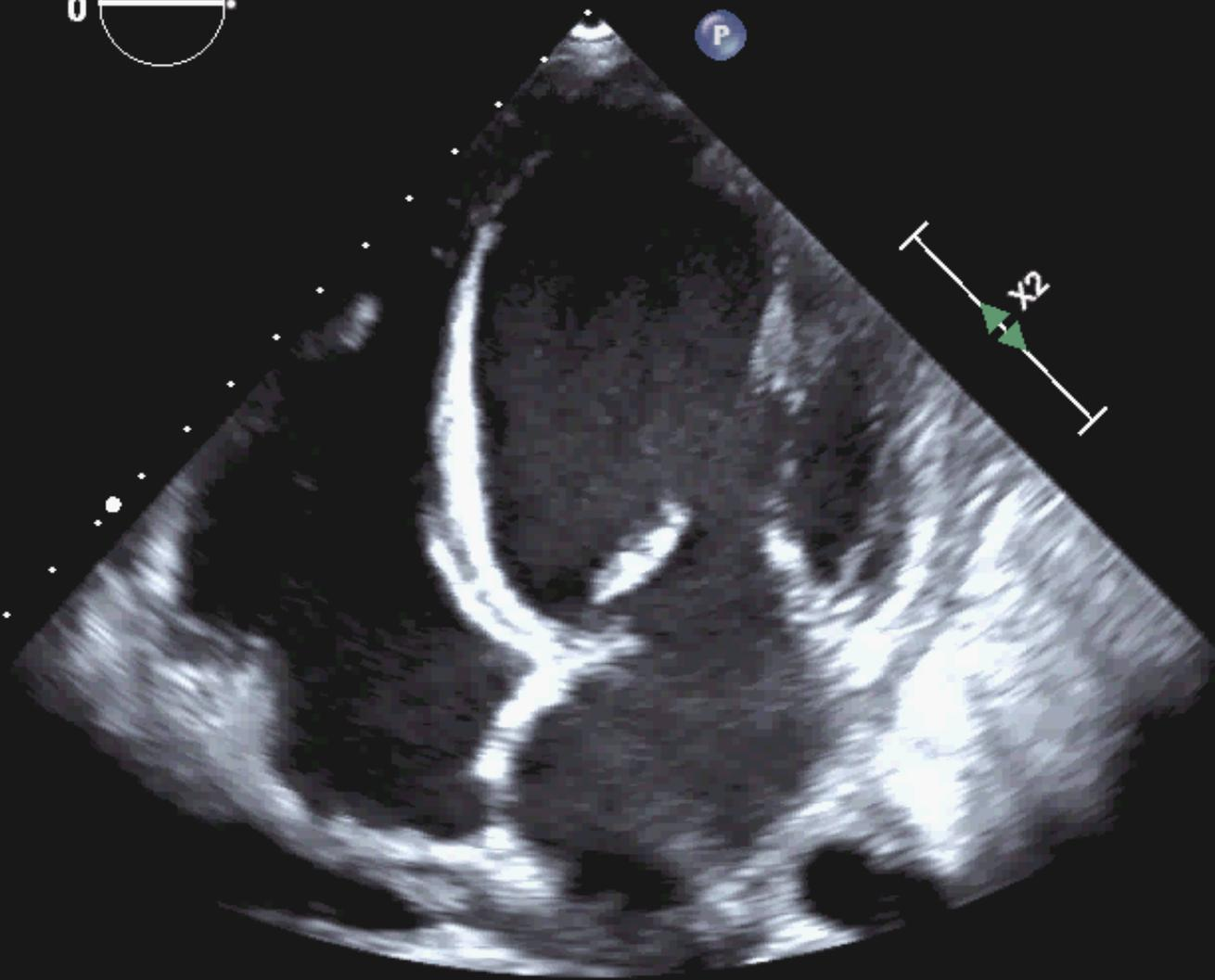

110 bpm

AKINESIE ANTERO SEPTO APICAL FE 30% SL 3%





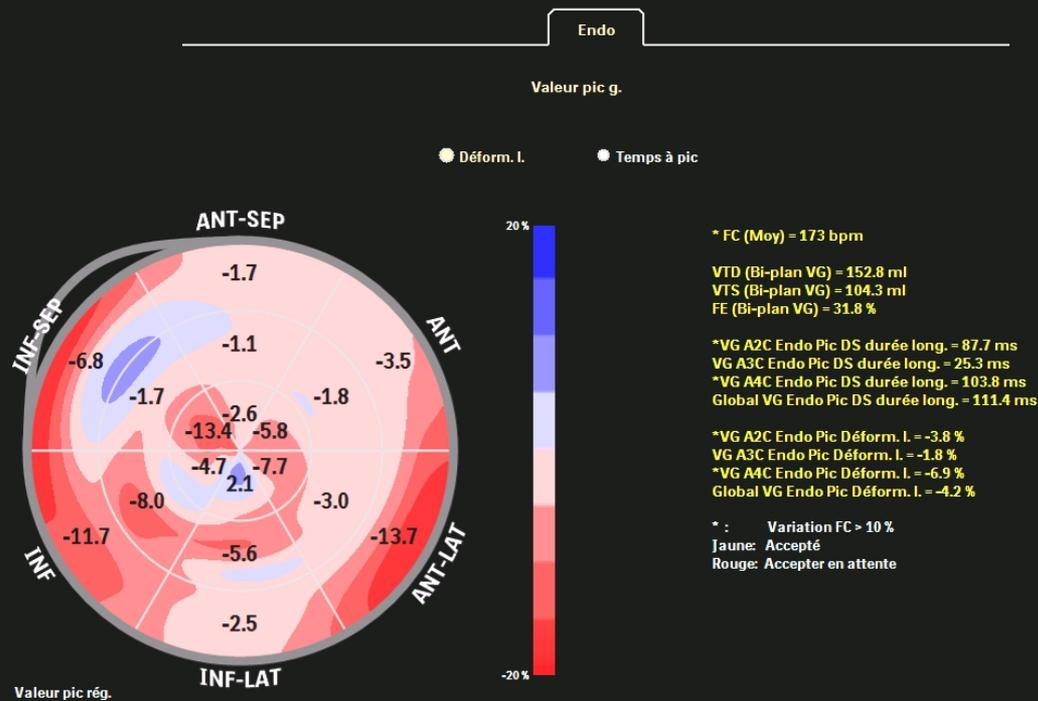

C'est un FIBROELASTOME !

Dr JEAN PIERRE ELBEZE IAT